## SDR<sup>®</sup> flow+ Bulk Fill Flowable

# Study and case compilation

THE DENTAL SOLUTIONS COMPANY™





More than 50 Mio. applications worldwide<sup>2</sup>

More than 84.000<sup>2</sup> dentists worldwide have tried the product

In a U.S. survey, over 85% of doctors claim SDR® flow+ has simplified their Class I and II restorative procedures<sup>3</sup>

- <sup>1</sup> SDR\* technology is included in several products such as SDR\*, SureFil SDR\* flow, SureFil SDR\* flow+ and also the new SDR\* flow+. It is self-levelling for excellent cavity adaptation, it enables dentists to bulk-fill up to 4 mm and exhibits extremely low polymerization stress.
- <sup>2</sup> Data on file.
- <sup>3</sup> SureFil SDR<sup>®</sup> flow Preferred Flowable Survey. Data on file.

## The SDR<sup>®</sup> bulk-fill technology

SDR® flow+ is the improved next generation of the leading and still unmatched flowable bulk-fill resin composite SDR®<sup>1</sup>. SDR® technology has been used with great success in restorative dentistry since 2009. This bulk fill composite technology has unique characteristics: it is self-levelling for excellent cavity adaptation, it enables dentists to bulk-fill up to 4mm instead of placing and curing multiple composite layers in Class I and II restorations and it exhibits extremely low polymerization stress.

Numerous studies have proven the performance and longevity of restorations with SDR® technology.

# The SDR<sup>®</sup> bulk-fill technology – up to 40% placement time saving versus layering technique

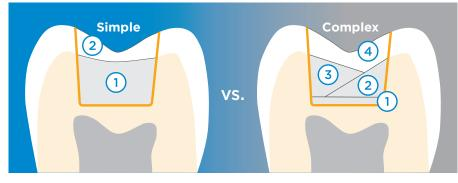

## SDR<sup>®</sup> bulk-fill procedure

#### Bonding

- SDR<sup>®</sup> flow+
- 2 Capping Layer: Universal composite

## **Conventional procedure**

#### - Bonding

- 1 Flowable Liner
- 2 Increment 1: Universal Composite
- (3) Increment 2: Universal Composite
- Increment 3: Universal Composite

## Case: Disto-occlusal Composite Resin

A 38 year old male patient presented a failed Class II DO composite restoration on a lower molar. After radiographic and clinical examination, the patient was anesthetized, and the old failed restoration, as well as the caries lesion, was removed. The Class II DO cavity restoration was performed using an optimized approach, using the Palodent® V3 sectional matrix system, the universal adhesive system Prime&Bond elect® in the selective etching mode, the low polymerization stress, self-leveling, bulk-fill composite SDR®1, the universal composite TPH Spectra® and Enhance® Finishers.



Dr. A. Reis Sao Paolo, Brazil

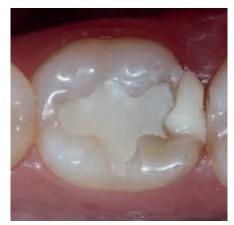

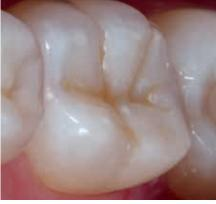

Before

After

## Conclusion

This case study shows a typical situation where most dentists face three common issues: postoperative sensitivity, composite adaptation and contact point creation. In order to reduce the chance of postoperative sensitivity, the selective etching approach was used with a universal adhesive.

For perfect composite adaptation, the low polymerization stress, self-leveling, bulk-fill composite SDR®1 was used. In addition, for perfect proximal contour and optimal creation of a tight contact point, the sectional matrix system Palodent® V3 was used.



#### References

Kumagai RY, Zeidan LC, Rodrigues JA, Reis AF, Roulet JF. Bond strength of a flowable bulk-fill resin composite in class II MOD cavities. J Adhes Dent. 2015 Aug;17(5):427-32.

Rosatto CM, Bicalho AA, Veríssimo C, Bragança GF, Rodrigues MP, Tantbirojn D, Versluis A, Soares CJ. Mechanical properties, shrinkage stress, cuspal strain and fracture resistance of molars restored with bulk-fill composites and incremental filling technique. J Dent. 2015 Dec;43(12):1519-28.

Van Dijken JW, Pallesen U. Posterior bulkfilled resin composite restorations: A 5-year randomized controlled clinical study. J Dent. 2016 Aug;51:29-35.

Van Ende A, De Munck J, Van Landuyt K, Van Meerbeek B. Effect of bulk-filling on the bonding efficacy in occlusal class I cavities. J Adhes Dent. 2016;18(2):119-24.

<sup>1</sup> SDR\* technology is included in several products such as SDR\*, SureFil SDR\* flow, SureFil SDR\* flow+ and also the new SDR\* flow+. It is self-levelling for excellent cavity adaptation, it enables dentists to bulk-fill up to 4 mm and exhibits extremely low polymerization stress. Last, in order to create a nice occlusal anatomy and obtain a perfect shade match, a modern universal composite was applied.

The combination of all these dental materials from Dentsply Sirona allows easier, faster and predictable placement of Class II restorations.

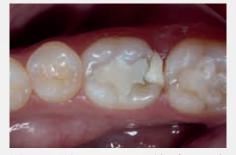

1. Pre-operative appearance with a fractured Class II DO composite restoration.

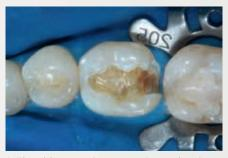

2. The old composite restoration and caries were removed. Note that the distobuccal cusp was also compromised.

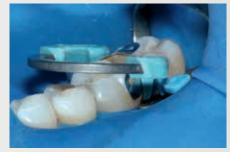

3. The Palodent\* V3 sectional matrix system was placed using the Universal Ni-Ti ring and the 6.5 mm matrix to prevent gaps in gingival-axial corner.

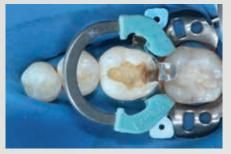

4. The hollow underside of the wedge allows placement of a second wedge from the opposite side for a tight gingival margin.

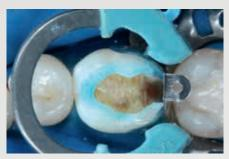

5. Enamel margins were selectively etched with phosphoric acid.

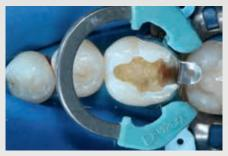

6. Note the chalky white appearance after rinsing off the phosphoric acid and air-drying.

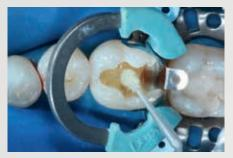

7. Prime&Bond elect® was applied in the selective etching mode.



8. After solvent evaporation, light curing was performed with SmartLite® Focus® curing light.

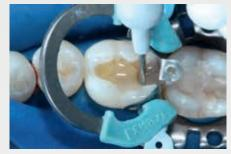

9. In one single increment of up to 4 mm, SDR<sup>\*1</sup> was inserted to replace the dentin structure. Light activation was performed for 20 sec with SmartLite<sup>\*</sup> Focus<sup>\*</sup>.

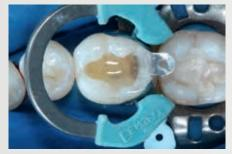

10. Afterwards, TPH Spectra® (shade A1), was used for the occlusal surface. First, a composite increment was inserted for reconstruction of distal proximal ridge.

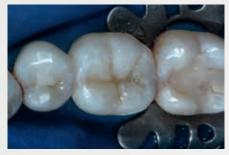

11. Appearance after placement of the composite. Note the characterization stains.

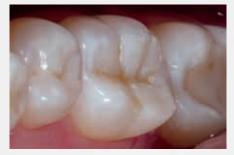

12. Result after using Enhance<sup>®</sup> Finishing System, followed by the Enhance<sup>®</sup> PoGo<sup>®</sup> Polishing System to improve the final luster and minor occlusal adjustment.

# Technical performance of SDR® bulk-fill technology

## Low shrinkage stress

## Shrinkage stress of resin composites

## Objective

Monomer development for a reduced shrinkage of composite materials still challenges the modern research. The purpose of this study was to analyze the shrinkage behavior of an innovative composite material for dental restorations based on a resin system that is claimed to control polymerization kinetics having incorporated a photoactive group within the resin.

## Method

Shrinkage stress development within the first 300 s after photoinitiation was evaluated (n = 10). SDR®1 was measured in comparison to regular methacrylate-based micro- (Esthet:X® Flow) and nano-hybrid flowable RBCs (Filtek Supreme Plus Flow). Additionally, the high viscosity counterparts of the two regular flowable methacryate-based composites (Esthet:X® HD and Filtek Supreme Plus) as well as a low shrinkage silorane-based micro-hybrid composite (Filtek Silorane) were considered. The curing time was 20 s (LED unit Freelight2, 3M-Espe, 1226 mW/cm<sup>2</sup>).

## Results

SDR®<sup>1</sup> achieved the significantly lowest contraction stress (1.1 ± .01 MPa) followed by the silorane-based composite (3.6 ± .03 MPa), whereas the highest stress values were induced in the regular methacrylate-based flowable composites Esthet:X® Flow (5.3 ± .3 MPa) and Filtek Supreme Flow (6.5 ± .3 MPa). SDR®<sup>1</sup> achieved also the lowest shrinkage rate (maximum at 0.1 MPa/s). For all analysed materials, no significant difference in the micro-mechanical properties between top and bottom were found when measured on 2 mm thick increments 24 h after polymerization. The categories of flowable materials performed in the measured micro-mechanical properties significantly inferior when compared to the hybrid-composites, showing lower Vickers hardness (HV) and modulus of elasticity (E) and predominantly higher creep and plastic deformation. Within the flowable RBCs, SDR®<sup>1</sup> achieved the lowest Vickers hardness, the highest modulus of elasticity, the highest creep and showed the significantly lowest elastic deformation.

N. Ilie Munich, Germany

<sup>&</sup>lt;sup>1</sup> SDR\* technology is included in several products such as SDR\*, SureFil SDR\* flow, SureFil SDR\* flow+ and also the new SDR\* flow+. It is self-levelling for excellent cavity adaptation, it enables dentists to bulk-fill up to 4 mm and exhibits extremely low polymerization stress.

#### Conclusion

SDR®<sup>1</sup> revealed the lowest shrinkage stress and shrinkage-rate values in comparison to regular methacrylate composites but intermediate micromechanical properties. Being at the same time more rigid (higher modulus of elasticity) and more plastic (low We/Wtot and high creep values) as the regular flowable materials, its effect on interfacial stress build-up cannot be easily predicted.

Other Dentsply Sirona brands used in this study: Esthet:  $X^{\circledast}$  HD, Esthet:  $X^{\circledast}$  flow

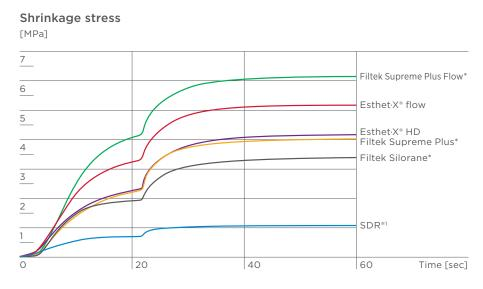

Comparison of the shrinkage stress development (averaged curves, n = 10) as a function of time, for SDR<sup>\*1</sup> with controlled polymerization, the silorane-based microhybrid composite and four regular methacrylate-based composites.

Source: Investigations on a methacrylatebased flowable composite-based on the SDR<sup>®</sup> technology (Ilie N, Hickel R, Dental Materials 27 (2011), 348-355)

- \* Not registered trademarks of Dentsply Sirona, Inc.
- <sup>1</sup> SDR\* technology is included in several products such as SDR\*, SureFil SDR\* flow, SureFil SDR\* flow+ and also the new SDR\* flow+. It is self-levelling for excellent cavity adaptation, it enables dentists to bulk-fill up to 4 mm and exhibits extremely low polymerization stress.

## Marginal Adaptation



N. Scotti Turin, Italy

## Microleakage at enamel and dentin margins with a bulk-fill flowable resin

## Objective

The aim of this in vitro study was to evaluate the marginal sealing ability of a bulk fill flowable resin composite – SureFil SDR®1 – on both enamel and dentin substrates.

## Method

In total, 48 non-carious molars were selected and four Class V cavities were prepared at the CEJ (cemento-enamel junction) of each sample. Cavities were filled with Venus Diamond (Heraeus Kulzer), Venus Diamond Flow (Heraeus Kulzer) and SureFil SDR®I (Dentsply Sirona). Samples were divided into two groups: First group samples were immersed in a methylene blue solution for 30 min at 25 °C. Second group samples were artificially aged by thermocycling (TC) and then treated with methylene blue. Samples were sectioned in the center of the restoration and observed with a 40x stereomicroscope, and the percentage of cavity infiltration was calculated.

## Results

Results were analyzed statistically by ANOVA (P < 0.05). The amount of infiltration was significantly lower for the enamel substrate compared with dentin (P = 0.0001) and in samples immediately immersed compared with those that were thermocycled aged (P = 0.011). The interaction between the composite material and the marginal substrate significantly affected dye penetration (P = 0.006).

## Conclusion

Bulk fill flowable resins provided significantly better marginal seal in dentin, both before and after thermocycling. Nanohybrid resin composites and bulk fill flowable resins showed similar microleakage values at enamel margins.

<sup>&</sup>lt;sup>1</sup> SDR\* technology is included in several products such as SDR\*, SureFil SDR\* flow, SureFil SDR\* flow+ and also the new SDR\* flow+. It is self-levelling for excellent cavity adaptation, it enables dentists to bulk-fill up to 4 mm and exhibits extremely low polymerization stress.

## Class V Microleakage vs. Thermocycling (TC)

Percentage microleakage [%]

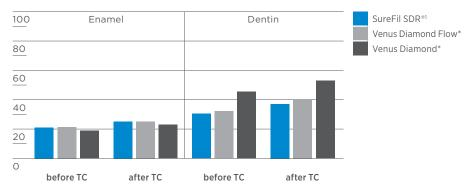



40x picture of a sectioned sample with the calculation of the percentage of dye penetration (3-4; 40%) relative to the total length of the restoration interface (1-2; 100%)

Source: Microleakage at enamel and dentin margins with a bulk fill flowable resin (Scotti N, Comba A, Gambino A, Paolino DS, Alovisi M, Pasqualini D, Berutti E, Eur J Dent. 2014; 8:1-8)

\* Not registered trademarks of Dentsply Sirona, Inc.

## Radiopacity

## Radiopacity of bulk-fill composites

#### Objective

Radiopacity indicates the visibility of composite restorations on X-ray radiographs. The aim was to evaluate the radiopacity of different bulk-fill composites.

#### Method

The radiopacity was measured based on ISO 4049. 1.0 mm thick disk composite specimen was cured in disk stainless steel mold, 1 mm thick x 30 mm in diameter, with Triad 2000 for 2 minutes each side. Radiopacity of a restorative material was determined by comparing the optical density of a radiograph of a 1.0 mm thick cured material to that of a 0.5, 1.0, 1.5, 2.0, 2.5, 3.0, 3.5 mm stepped standard aluminum block.

#### Results

The restoration with SDR® flow+ will have better visibility than the restorations with lower radiopacity restorative materials.

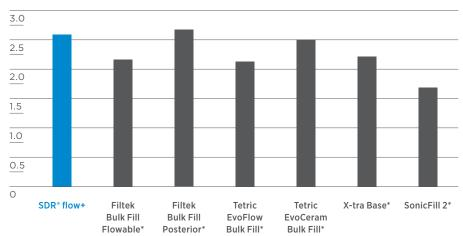

## Radiopacity of Bulk Fill Flowable and Bulk Fill Posterior

[mm Al]

\* Not registered trademarks of Dentsply Sirona, Inc.

<sup>1</sup> Internal R&D test report. Data on file.

# Clinical proof of SDR® bulk-fill technology

## 3 year recall report

A Three Year Clinical Evaluation of Class II Composite Resin Restorations using SureFil SDR® and an experimental composite resin or Esthet X® HD J. Burgess, C. Munoz

## Objective

A three year clinical trial to evaluate the in vivo success of two groups of Class II composite resin restorations both using SureFil SDR®1 (Dentsply Sirona) as the dentin replacement material, one group used an experimental enamel replacement composite and another used Esthet X® HD (Dentsply Sirona) as the enamel replacement material.

#### Method

Eighty-seven subjects were enrolled into this clinical trial in US dental schools, receiving a total of 170 Class I and II restorations. All cavity preparations were etched for 15 seconds with 37% phosphoric acid, then rinsed and dried but not desiccated. Prime&Bond® NT Bonding Agent (Dentsply Sirona) was applied to all dentin and enamel surfaces and light cured for 10 seconds. SureFil SDR®1 Bulk Fill Flowable (Dentsply Sirona) was then applied in increments up to 4 mm as needed to fill the cavity to the level of the dentin-enamel junction. An experimental low stress micro-hybrid composite resin or EsthetX® HD High Definition Micro Matrix restorative (Dentsply Sirona) was then layered onto the base to complete the anatomic form of the restoration. Restorations were finished and polished using the Enhance® Finishing System (Dentsply Sirona) and the PoGo® One Step Diamond Micro-Polisher (Dentsply Sirona). Subjects were recalled for evaluation approximately six months, 12 months, 24 months and 36 months following placement of their restoration(s).

The clinical parameters relevant to the base material evaluated at baseline (within one week of placing restorations) and at each recall evaluation were as follows:

- Fracture/Surface Defects
- Proximal Contact
- Recurrent Caries
- Postoperative Sensitivity

A gingival index was also noted to measure the inflammatory state of the gingiva adjacent to the restoration.

#### Result

After 3 years, 86 restorations in 49 subjects were available for evaluation.

Criteria	SureFil SDR <sup>®1</sup> – Baseline (n = 170)	SureFil SDR®1 – 3 years (n = 86)
Retention	100%	99%
Proximal Contact	99%	90%
Recurrent caries	100%	97%
Fracture	100%	98%

#### Acceptable ratings at the 3-year recall

#### Conclusion

The results support the conclusion that the low stress resin when used as a bulk fill base in Class I and II restorations with a conventional universal composite resin as occlusal capping layer exhibited acceptable performance after three years.

Several restorations showed minor surface defects consistent with three years of intraoral function. In total, six fractures within the capping composite required repair. One restoration was replaced. There was essentially no post-operative sensitivity related to the use of the low stress resin, and the response of the gingiva in contact with the material was within normal limits. There were no observations of recurrent caries associated with the low stress resin and there were no reports of adverse events throughout the duration of the trial.

Source: Internal report # 765-540 (Feb 17, 2010); data on file.

## 5 year recall report

## Posterior bulk-filled resin composite restorations: A 5-year randomized controlled clinical study

## Objective

To evaluate in a randomized controlled study the 5-year clinical durability of a flowable resin composite bulk-fill technique in Class I and Class II restorations.

## Method

In total, 86 patients with one or two pair similar Class I or II cavities received 200 composite restorations by two dentists. The SDR®1 cavity of each pair was filled in bulks of 4 mm up to 2 mm short of the occlusal surface and covered with the hybrid composite Ceram·X® mono+. The other cavity was conventionally filled with Ceram·X® mono+ in 2 mm layers. The majority of the cavities were deep and had extended size. In all cavities, Xeno® V+ was applied as the adhesive. All restorations were in occlusion. The restorations were evaluated at baseline and then annually during 5 years.

#### Results

No post-operative sensitivity was reported. At 5 years, 183 restorations, 68 Class I and 115 Class II, restorations were evaluated. Ten restorations failed, 4 SDR®<sup>1</sup> and 6 conventionally layered restorations, all of which were Class II. The main reason of failure was tooth fracture and secondary caries resulting in annual failure rates of 1.1% for SDR<sup>®1</sup> and 1.3% for conventionally layered restorations. No significant differences were observed between bulk-filled and conventionally layered composite restorations for the evaluated criteria at the recall (p = 0.12).

## Conclusion

The stress decreasing flowable bulk-fill resin composite technique showed good durability during the 5 year follow-up.

Source: van Dijken JWV, Pallesen U. 2016: Posterior bulk-filled resin composite restorations: A 5-year randomized controlled clinical study; J Dent 2016 Aug; 51:29-35.

<sup>1</sup> SDR\* technology is included in several products such as SDR\*, SureFil SDR\* flow, SureFil SDR\* flow+ and also the new SDR\* flow+. It is self-levelling for excellent cavity adaptation, it enables dentists to bulk-fill up to 4 mm and exhibits extremely low polymerization stress.



Prof. J. van Dijken Umeå, Sweden

Acceptable	ratings	at the	5-year	recall
------------	---------	--------	--------	--------

Criteria	SDR <sup>⊚1</sup> bulk-fill procedure (n = 92)	Conventional layering procedure (n = 91) 94.5%		
Anatomical form	96.7%			
Marginal discoloration	100%	100%		
Marginal adaptation	96.7%	95.6%		
Color match	100%	98.8%		
Surface roughness	100%	100%		
Secondary caries	97.8%	97.8%		

## 6 year recall report

In another study, a total of 98 Class I and Class II restorations were evaluated at recall. 49 restorations using SDR®<sup>1</sup> and Ceram·X® in the bulk fill technique were intraindividually compared to the number using just Ceram·X® composite in the layering technique as described above.

- Clinically safe
- Highly acceptable clinical durability
- Clinical performance and failure rate was equivalent to conventional layering (3 restorations each)

The AFR (annual failure rate) observed belong to the lowest ones reported in Class II clinical follow ups with equal clinical design without patient selection.

Source: van Dijken JWV, Pallesen U, 2017: Bulk-filled posterior resin restorations based on stress-decreasing resin technology: a randomized, controlled 6-year evaluation.; Eur J Oral Sci. 2017 Aug;125(4):303-309.

<sup>1</sup> SDR\* technology is included in several products such as SDR\*, SureFil SDR\* flow, SureFil SDR\* flow+ and also the new SDR\* flow+. It is self-levelling for excellent cavity adaptation, it enables dentists to bulk-fill up to 4 mm and exhibits extremely low polymerization stress.





Prof. J. van Dijken Umeå. Sweden

## Further indications for SDR® flow+

## Direct post-endodontic restorations

# Effect of Bulk-filling on the Bonding Efficacy in Occlusal Class I Cavities

A. van Ende Leuven, Belgium

## Objective

To evaluate the effect of bulk filling Class I posterior cavities on bonding to cavity-bottom dentin.

#### Method

Two flowable "base" bulk-fill composites (Filtek Bulk Fill Flowable, SDR®1), one paste-like "full-body" bulk-fill composite (Tetric EvoCeram Bulk Fill) and one conventional paste-like composite (Filtek Z100) were bonded (G-ænial Bond) to either a flat surface ( $3.5 \times 3.5 \times 4$  mm; C-factor: 0.18) or a Class I cavity ( $3.5 \times 3.5 \times 4$  mm; C-factor: 5.8). After 1-week water storage, the restorations were sectioned to obtain 4 rectangular microspecimens that were subjected to microtensile bond strength ( $\mu$ TBS) testing.

## Results

No significant differences in  $\mu$ TBS were recorded between all composites when bonded onto a flat surface (p > 0.05). When bonded into a Class I cavity, the  $\mu$ TBS of all composites except SDR<sup>®1</sup> significantly decreased (p < 0.001).

## Conclusion

Both the configuration factor and the type of bulk-fill composite were found to have a great impact on bonding to cavity-bottom dentin.

Source: J Adhes Dent. 2016;18(2):119-24



Dr. M. Holzmeier Crailsheim, Germany

# Case: Direct post-endodontic treatment of Class I and II restorations

The present case shows the use of SDR<sup>®</sup> flow+ for coronal sealing and bulk-filling of endodontic cavities in one single step.

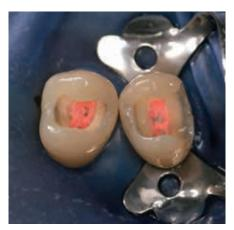

Before



#### Conclusion

Given the depth of many access cavities, the possibility of bulk-filling cavities is also important in postendodontic treatment. In the present case SDR® flow+ was used to fill Class I and II cavities in bulk up to 4 mm immediately after the root canal treatment. The self-levelling consistency as well as the reduced polymerization shrinkage stress of SDR® flow+ in cavities (Van Ende et al. 2016) allows both optimal adaptation and adhesion to the cavity and thus coronal sealing of the root canal filling. Another advantage of this bulk-filling composite is its transparency allowing an easy retrieval of the root canal filling, e.g. in case of a subsequent post placement. This case took place with the collaboration of Dr. Garlichs (Kiel, Germany).

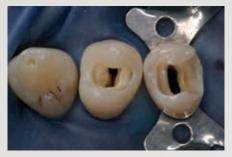

1. Direct restorations Class I and II after endodontic treatment. The access cavities showing the root canals.

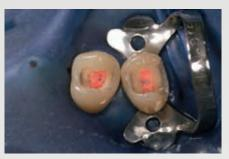

2. Root canals were obturated with guttapercha and sealer (AH\* Plus).

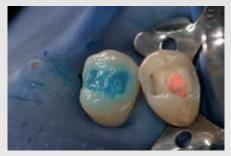

3. Etching procedure with phosphoric acid gel (Conditioner 36).

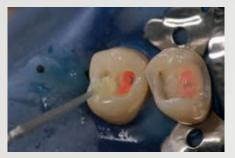

4. After rinsing and drying of the cavity the etch&rinse adhesive Prime&Bond® XP was applied. The adhesive was gently air-blowed and light-cured.

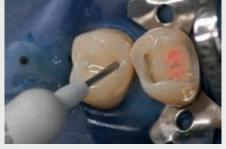

5. Bulk-filling (one increment, up to 4 mm) of the Class I cavity with SDR® flow+ and subsequent light-curing for 20 sec.

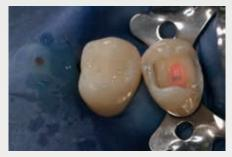

6. Occlusal surface was restored with the universal composite ceram. $x^*$ .

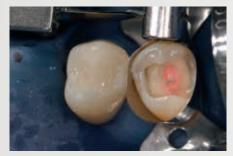

7. A circumferential matrix band was placed around the second tooth. tooth, followed by the application of Prime&Bond\* XP.

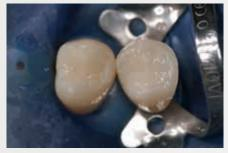

8. After bulk-filling the Class II cavity with SDR\* flow+ the occlusal surface was reconstructed with a 2 mm layer of ceram.x\*.

## SDR® bulk-fill technology in pediatric dentistry



P. Jasiński Warsaw, Poland

# Clinical evaluation of restorative materials for primary teeth

## Objective

This randomized control trial evaluated restorations in Class I and Class II cavities in primary molars. 200 fillings were placed using composite materials (Filtek Z250 and SDR®1), glass-ionomer cements (Fuji IX GP, ChemFil® Rock), and a resin-modified glass-ionomer cements (Fuji II LC).

## Method

Clinical evaluation was performed at baseline and at 1 year using modified USPHS criteria. At 1-year recall, 33 SDR®1, 28 Fuji II LC, 40 ChemFil® Rock, 28 Fuji IX GP, 24 Filtek Z250 restorations were assessed. Mean scores for materials were compared using Kruskal-Wallis test at a 0.05 probability level.

## Results

No significant differences between all materials were detected after one year for all evaluated clinical criteria (p > 0.05). The comparison of restoration performance for all five groups showed a significant increase in surface staining in the Fuji IX GP and ChemFil® Rock groups (p = 0.001) and deterioration of marginal integrity in the Fuji IX GP group compared to the SDR®1 group (p = 0.024). Significant decrease in marginal adaptation (p = 0.002) for ChemFil® was observed. Results for post-operative hypersensitivity, tooth vitality and recurrence of caries, erosion, abfraction showed no significant changes between all groups.

## Conclusion

In total, 98.2% SDR®<sup>1</sup>, 95.2% Fuji II LC, 88% ChemFil<sup>®</sup>, 87.2% Fuji IX and 98.4% Filtek Z250 were assessed as excellent.

Other Dentsply Sirona brand used in this study: ChemFil® Rock

<sup>1</sup> SDR\* technology is included in several products such as SDR\*, SureFil SDR\* flow, SureFil SDR\* flow+ and also the new SDR\* flow+. It is self-levelling for excellent cavity adaptation, it enables dentists to bulk-fill up to 4 mm and exhibits extremely low polymerization stress.

18

## Surface staining

Percentage of restorations [%]

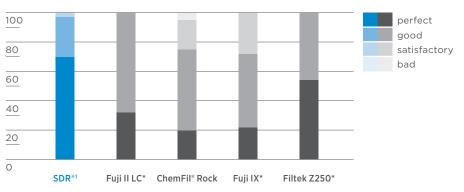

## Fracture of material and retention

Percentage of restorations [%]

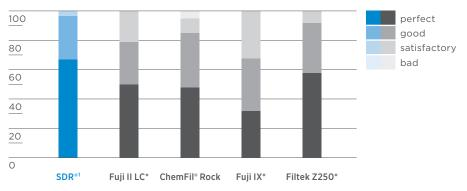

#### Marginal adaptation

Percentage of restorations [%]

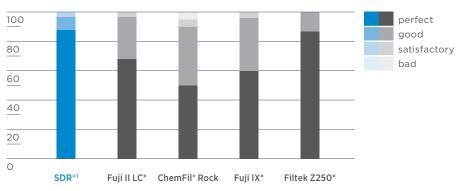

Source: Clinical evaluation of restorative materials for primary teeth (Jasiński P, Sobiech P, Korporowicz E, Gozdowski D, Olczak-Kowalczyk D, European Academy of Pediatric Dentistry, Strasbourg, 2012, OPD 185)

- \* Not registered trademarks of Dentsply Sirona, Inc.
- <sup>1</sup> SDR\* technology is included in several products such as SDR\*, SureFil SDR\* flow, SureFil SDR\* flow+ and also the new SDR\* flow+. It is self-levelling for excellent cavity adaptation, it enables dentists to bulk-fill up to 4 mm and exhibits extremely low polymerization stress.



Dr. V. Ehlers Mainz, Germany

# Case: Advantages of using SDR® in Pediatric Dentistry

Bulk-fill materials have been developed to facilitate a filling to be placed quickly and reliably with a single layer of up to 4 mm thickness [1-3]. The flowable bulk-fill material SDR®1 (Dentsply Sirona), which excels by virtue of its extremely low shrinkage stress, has been available since 2010 [4,5]. Since 2014 it is also approved for Class I and II deciduous tooth fillings in the posterior region without an additional capping layer. This extension of indications is a major benefit for the practitioner – especially in pediatric dentistry.

Bulk-fill materials are ideal for deciduous teeth, where the focus is on rapid application and reliability of the materials used. The time saving in filling placement is a crucial advantage, both in regular treatment of children, as well as in the treatment of children under general anesthesia. The reduced abrasion resistance of flowable bulk-fill materials is compatible with the natural deciduous tooth abrasion and so is not to be viewed as a disadvantage in the wear phase of primary dentition.

## **Patient cases**

Three cases treating decidiuous teeth (Class I and II) in the posterior region using  ${\rm SDR}^{\circledast 1}$  are presented below.

## Treatment of a 9-year-old boy with hemophilia A

A 9-year-old boy with severe hemophilia A presented a carious lesion on the upper left deciduous molar (Fig. 1). Following excavation and preparation of the cavity margin, the AutoMatrix® system (Dentsply Sirona) was applied (Fig. 2). A self-etch all-in-one adhesive (Xeno® V+, Dentsply Sirona) was applied and light-cured. SDR®<sup>1</sup> was applied directly with its Compula® Tip. Here it is important that the metal cannula is placed on the proximal cavity floor and is extracted while continuously extruding the low-viscosity material. The entire cavity was filled in one single increment and then light-cured for 20 seconds. As it was possible to ensure reliable contamination control using dental rolls and four-handed working, a rubber dam was not used, which was advantageous in view of the boy's medical history as a hemophiliac. This excluded potential traumatisation of the gingiva from the rubber dam clamp. Finally, the filling was finished with a fine diamond bur (Fig. 3) and the finishing and polishing system Enhance® (Dentsply Sirona).

<sup>&</sup>lt;sup>1</sup> SDR\* technology is included in several products such as SDR\*, SureFil SDR\* flow, SureFil SDR\* flow+ and also the new SDR\* flow+. It is self-levelling for excellent cavity adaptation, it enables dentists to bulk-fill up to 4 mm and exhibits extremely low polymerization stress.

## Treatment of a 5-year-old girl

The 5-year-old girl was a former general anesthesia patient who has since allowed herself to be treated in the dental chair. However, the child was restless and not very compliant, so treatment had to be kept short. This is where an all-in-one adhesive and a bulk-fill material is very helpful in therapy, as the treatment steps of conditioning and spraying off the etching gel or multiple layering of the filling are not necessary and the treatment can therefore be performed quickly. The patient presented three carious deciduous molars 85, 75 and 65 (Fig. 4). Following caries excavation on tooth 85 buccal, 75 occlusal and 65 occlusal (Fig. 5) using a round bur and a polymer bur, the all-in-one adhesive (Xeno® V+) was applied and then light-cured. SDR®<sup>1</sup> was applied in a single layer and light-cured. The fillings were finished and polished as described above.

In this case on tooth 85 buccal, the difference in shade to the primary tooth is hardly noticeable (Fig. 6). Similarly, with flat occlusal cavities, e.g. tooth 75 (Fig. 7) and 65 (Fig. 8), the higher translucency does not affect the final outcome. Experience has shown that children and parents are satisfied with the shade. It should certainly also be borne in mind that deciduous teeth are not subject to such high aesthetic requirements as permanent dentition. Tooth 85 was photographed in the course of a follow-up examination and shows the buccal filling after two years and an occlusal compomer filling after five years (Fig. 9). The occlusal SDR<sup>®1</sup> filling on tooth 75 was also photographed after two years (Fig. 10). Fig. 11 shows the occlusal filling on tooth 65 in a follow-up examination after 1½ years. The fillings were in a good clinical state in the follow-up examinations.

#### Treatment of a 4-year old boy under general anesthesia

The top priority in dental treatment of children under general anesthesia is to keep the anesthesia time as short as possible. That is why the use of dependable and quick-to-apply materials is recommended here, too. In total, the 4-year-old boy had 12 primary teeth to be treated, of which 9 were filled and 3 had to be extracted. The posterior fillings were carried out with SDR®1, whereas the front teeth were restored with the compomer Dyract® eXtra, dental shade A2 (Dentsply Sirona). The use of compomers is considered to be the worldwide standard for the restoration of primary tooth defects [6]. In the course of general anesthesia treatment, the carious tooth 64 was excavated (Fig. 12). Excavation was performed as previously described and conditioning also used an all-in-one adhesive. Following finishing and polishing, the filling covered the occlusal surface, as well as the palatal surface of the tooth (Fig. 13).

#### References

[1] Fleming, G. J., Awan, M., Cooper, P. R., Sloan, A. J.: The potential of a resincomposite to be cured to a 4 mm depth. Dent Mater 24, 522-529 (2008)

[2] Burgess, J., Cakir, D.: Comparative properties of low-shrinkage composite resins. Compend Contin Educ Dent 31, 10-15 (2010)

[3] Roggendorf, M. J., Krämer, N., Appelt, A., Naumann, M., Frankenberger, R.: Marginal quality of flowable 4-mm base vs. conventionally layered resin composite. J Dent 39, 643-647 (2011)

[4] Ilie, N., Hickel, R.: Investigations on a methacrylate-based flowable composite based on the SDR\* technology. Dent Mater 27, 348-355 (2011)

[5] Rullmann, I., Schattenberg, A., Marx, M., Willershausen, B., Ernst, C. P.: Photoelastic determination of polymerization shrinkage stress in low-shrinkage resin composites. Schweiz Monatsschr Zahnmed 122, 294-299 (2012)

[6] Krämer, N., Frankenberger, R.: Compomers in restorative therapy of children: a literature review. Int J Paediatr Dent 17, 2-9 (2007)

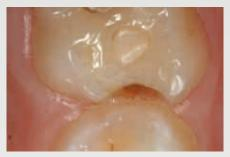

1. Caries mesio-occlusal on tooth 65.

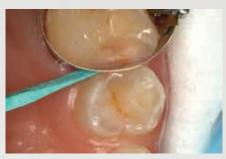

2. Tooth 65 after caries excavation and matrix and wedge application.

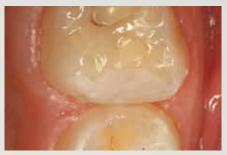

3. Class II SDR®1 filling on tooth 65.

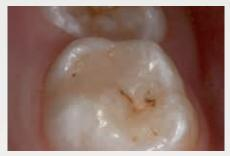

4. Carious lesion on tooth 65 occlusal.

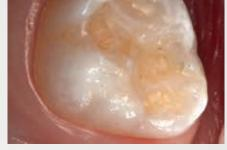

5. Situation after caries excavation on tooth 65.

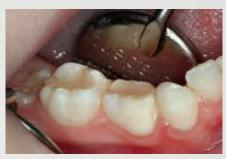

6. Buccal SDR<sup>®1</sup> filling on tooth 85.

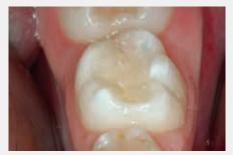

7. Occlusal SDR®1 filling on tooth 75.

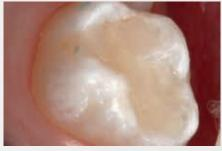

8. Occlusal SDR®1 filling on tooth 65.

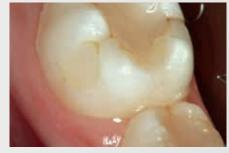

9. Examination of the buccal bulk filling after two years and the occlusal compomer filling on tooth 85 after five years.

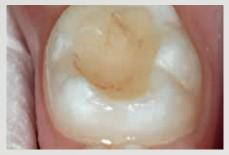

10. Examination of the SDR®1 filling on tooth 75 after two years.

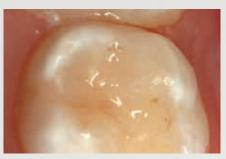

11. Examination of the SDR  $^{\ast 1}$  filling on tooth 65 after 1  $\frac{1}{2}$  years.

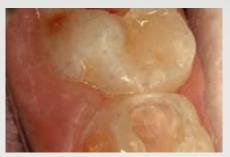

12. Tooth 64 after caries excavation.

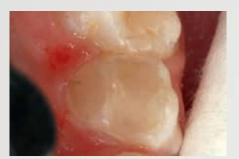

13. Occlusopalatal filling on tooth 64.

## Core build-up



Dr. J. Dao Montpellier, France

## Case: Indirect Crown Restoration

This case shows a posterior tooth with an endodontic treatment followed by an indirect crown restoration. SDR® flow+ is used as a core build up material before the crown was seated.

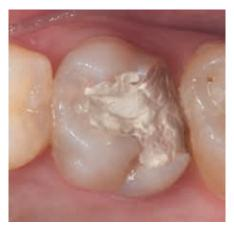

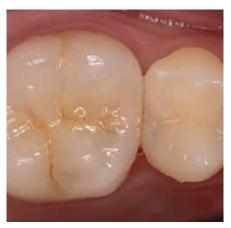

Before

After

## Conclusion

This case involves the use of SDR® flow+ composite as a core build-up material. The outstanding flowability of SDR® flow+ composite allows complete filling of the pulp cavity, even in the smallest recesses; the composite was placed in two stages to ensure thorough polymerisation. The periphery of the tooth was then prepared, preserving a layer of enamel at the preparation margin to ensure effective bonding of an all-ceramic crown. This was bonded with the Calibra® system. This protocol thus avoids iatrogenic mechanical strains on the tooth roots during core build-up. This treatment, involving a tooth/restoration monoblock with SDR® flow+ composite and crown using only adhesive techniques, provides for outstanding biomechanical and aesthetic results.

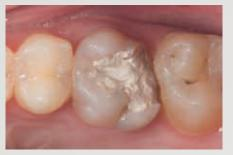

1. Tooth with a temporary restoration after endodontic treatment.

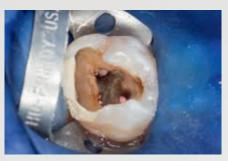

2. After removal of the temporary cement and etching with phosphoric acid.

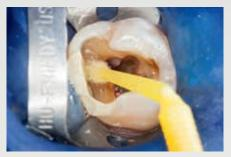

3. Application of the etch&rinse adhesive Prime&Bond® XP

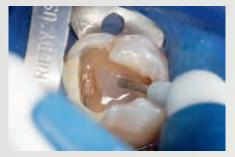

4. First layer of SDR<sup>®</sup> flow+ was placed at the cavity bottom. SDR<sup>®</sup> flow+ self-levels within a few seconds and can be applied up to 4 mm.

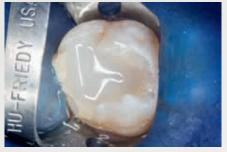

5. SDR\* flow+ first increment was light-cured for 20 sec, before a second layer of SDR\* flow+ was placed and light-cured.

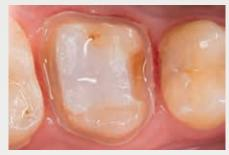

6. View of the tooth – with the SDR® flow+ core prepared for crown seating.



7. Impression taking with Aquasil® Putty soft and Aquasil® Ultra Light LV.

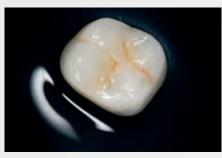

8. The ceramic crown was etched with hydrofluoric acid.

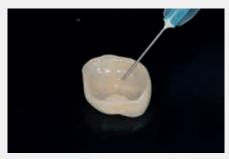

9. Calibra® Silane was applied and dried.

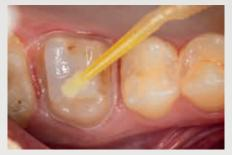

10. After having etched tooth surfaces, Prime&Bond® XP mixed with the Self Cure Activator was applied and dried.

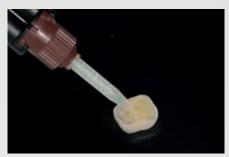

11. Before seating the crown, a homogeneous and thin film of Calibra® Automix was placed on the inner surfaces of the crown.

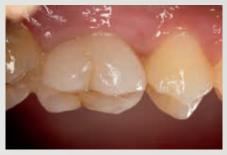

12. The crown was light-cured from each side.

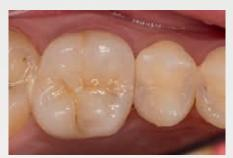

13. Final result.

For more information visit www.dentsplysirona.com. Find us on **f** www.facebook.com/dentsplysirona.restorative

K79200242-02 © Dentsply Sirona 07/2018



THE DENTAL SOLUTIONS COMPANY™