3D-printed surgical guide for implantology and 3D-printed temporary restoration

Case Description

A 58-year-old male patient presented himself to my practice with a missing tooth #30 to restore the natural chewing function while preserving healthy tooth structure. The gap 5.2. The design was completed in about three minutes with was to be restored with an implant and a ceramic crown (Cercon HT + XT). For the highest possible predictability of the clinical outcome and safety during implementation, I planned and implemented the treatment digitally (Backward Planning).

had a radiation exposure of about 6 µSv (30% of an OPG). It was created for this purpose using the Orthophos SL 3D. We also took digital impressions of both jaws with the Primescan AC. After selecting the "Implant planning" workflow in the CEREC software, we calculated a functionally adapted virtual crown. The treatment planning itself was carried out The implant was guided through the template and inserted in the SICAT Implant 2.0 software (SICAT, Bonn). Firstly, the scan data and the virtual restoration from the CEREC software were overlaid with the DVT and the course of the alveolar nerve was visualized. Based on this diagnostic denture, which had been fabricated in the meantime, could information, it was possible to correctly plan the implant be placed during re-entry, three months later, in accordance prosthetically, considering the anatomical structures. The

surgical guide required for guided implant placement was designed in accordance with the planning in CEREC SW the transfer to the inl ab 22 CAM software.

The preparing of the production via 3D printing with Primeprint was fully automated and was done in a few clicks. The guide was created with Primeprint Guide material in the Primeprint Solution, the 3D-printer and We started with a low-dose DVT of the right mandible that the Post Processing Unit (PPU). After printing, the object was manually transferred with the Primeprint Box from the 3D-printer to the PPU, where it received its final properties through post-processing (washing, drying, curing). In total, the process took about 80 minutes.

> with minimal invasiveness, without complications and as planned. Before wound closure, the implant position was digitally captured using Primescan AC so that the definitive with the Munich implant concept.

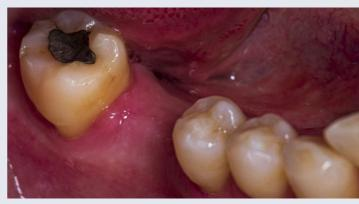

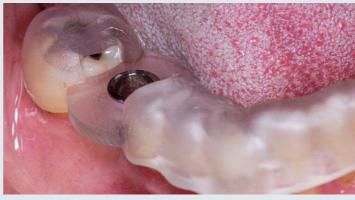

Discussion

I have had an excellent experience with digital implant planning for over ten years, especially due to the precise implementation with a surgical guide. Guides produced by 3D printing have a very high accuracy of fit, are cost-effective and can be sterilized. Patients are very impressed with the digital technology and smooth processes. They feel well taken care of and have no post-operative complaints.



Dr. Gerd Frahsek Velbert, Germany

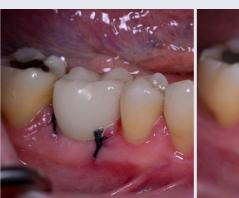

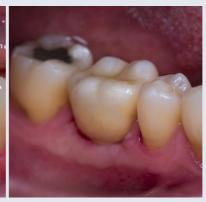



Before: Initial oral situation

Usage: 3D-printed surgical guide with Primeprint Guide material

After: 3D-printed temporary restoration with Primeprint Temp material (left) and final restoration (right)

Case Description in Pictures

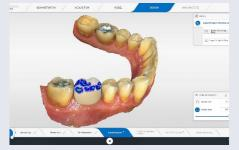

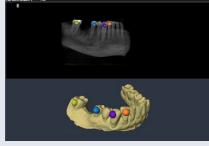

Fig 1: Impression with Primescan, 3D model including prosthetic proposal for restoration of tooth #30 in CEREC SW 5.2.

Fig. 2: Matching of model data and CBCT in the SICAT SW

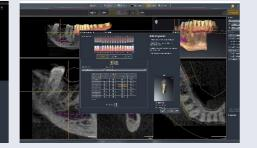

Fig. 3: Treatment planning including selection of the implant

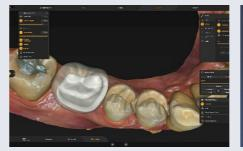

Fig 10: Design of the final restoration in the inLab SW 22

Fig. 11: Abutment made of Cercon ht

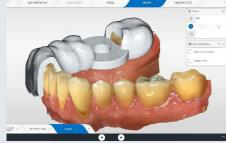

Fig. 4: Design of the surgical guide in CEREC SW 5.2

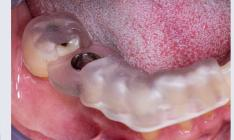

Fig 5: Printed surgical guide with inspection window

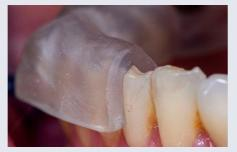

Fig 6: Accurate fit of the surgical guide on the teeth for stabilization

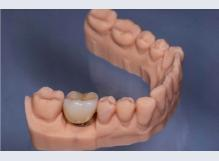

Fig 13: Final crown after bonding of abutment and TiBase on printed model

Fig 14: Design of the insertion tool for the abutment

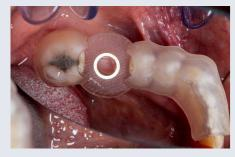

Fig. 7: Mirror image of the occlusal view of the surgical guide

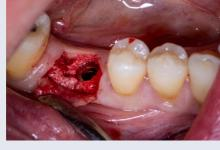

Fig. 8: Accurate drilling and implantation by using the printed surgical guide in the inLab CAM SW 22

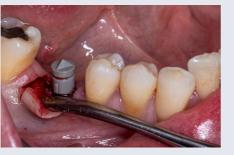

Fig 9: Intraoperative digital impression of the implant

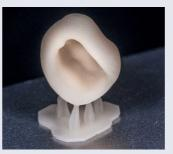

Fig 16: Temporary crown

processing for implant

uncovery restoration

after 3D printing and post-

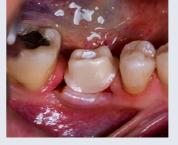

Fig 17: Insertion of the abutment during uncovery



 (\mathbb{N})

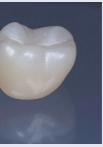

ML und crown made of Cercon xt ML

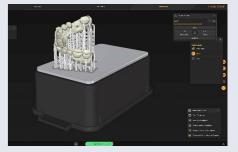

Fig 12: Preparation of printing the model with Primeprint Solution in inLab CAM 22

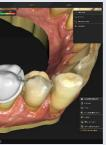



Fig 15: Preparation of the print job of the insertion tool and a temporary crown (copy of the final crown from Fig. 13) in inLab CAM 22

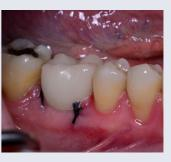

Fig. 18: Restoration with 3Dprinted temporary crown until the soft tissue heals

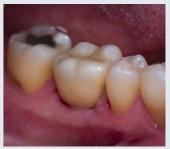

Fig. 19: Situation after incorporating the final restoration

New: order your ready-to-print temporary crown design from DS Core Create